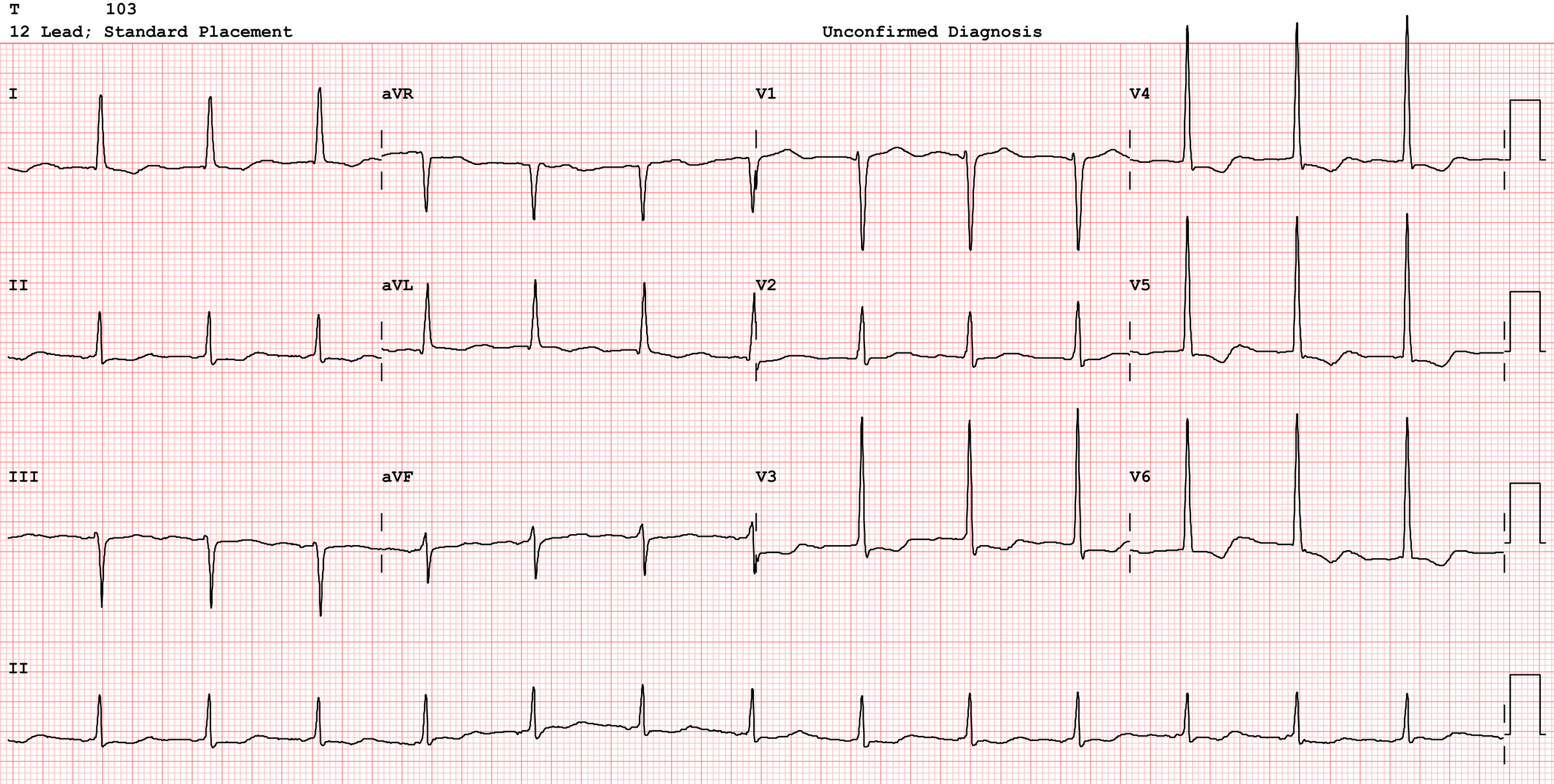
POLAM VENKATRAMREDDY 14/04/2021 11:37:06

75 Years Male SRINIVASA HEART CENTRE,HNK,WGL.

Rate	82	. SINUS OR ECTOPIC ATRIAL RHYTHM	P axis (-45,135)
RR	732	. BORDERLINE SHORT PR INTERVAL	PR int <120mS
PR	114	. ABNORMAL R-WAVE PROGRESSION, EARLY TRANSITION	QRS area>0 in V2
QRSD	90	. PROBABLE LVH WITH SECONDARY REPOL ABNRM	multiple LVH criteria
QT	392	. BASELINE WANDER IN LEAD(S) V6	
QTcB	458		
QTcF	435		
--AXIS--			
P	-71		
QRS	-9		
T	103		

- ABNORMAL ECG -

12 Lead; Standard Placement Unconfirmed Diagnosis



Device: Speed: 25 mm/sec Limb: 10 mm/mV Chest: 10.0 mm/mV F 60~ 0.15-150 Hz 100B CL P?